

Pituitary Adenoma Pathogenesis: The Presence Of E-Cadherin and Its Influence on Tumor Invasiveness

Graziella Alebrant Mendes*, Miriam da Costa Oliveira, Maria Beatriz Kohek and Júlia Fernanda Semmelman Pereira Lima

Postgraduate Program in Pathology, Brazil

*Corresponding author: Graziella Alebrant Mendes, Postgraduate Program in Pathology, Porto Alegre, RS, Brazil



ARTICLE INFO

Received:   February 16, 2019

Published:   March 08, 2019

Citation: Graziella Alebrant Mendes, Miriam da Costa Oliveira, Maria Beatriz Kohek, Júlia Fernanda Semmelman Pereira Lima. Pituitary Adenoma Pathogenesis: The Presence Of E-Cadherin and Its Influence on Tumor Invasiveness. Biomed J Sci & Tech Res 15(4)-2019. BJSTR. MS.ID.002731.

ABSTRACT

E-cadherin (ECAD) loss on cell surface is related to invasiveness, metastases and bad prognosis in several malignant tumors of epithelial origin. Pituitary adenomas are common and benign tumors; however, they can become aggressive and invade other tissues. The herein assessed research describe ECAD positivity in most pituitary adenomas, but the relation between ECAD and tumor invasiveness led to different results. Further research is needed in order to better understand the ECAD impact on tumor development.

Keywords: Pituitary Neoplasms; Cadherins; Cell Adhesion Molecules

Introduction

Cadherin of epithelial origin (ECAD) is a cell adhesion protein encoded by gene CDH1. Its loss on cell surface is related to invasiveness, metastases and bad prognosis in several malignant tumors of epithelial origin. ECAD has extracellular, transmembrane and cytoplasmic domain [1]. Several transcription factors are involved in epithelial-mesenchymal transition via E-cadherin repression,

including SLUG, TWIST and SNAIL [2,3]. Epithelial-mesenchymal transition is an important process for embryonic development, in which cells lose their epithelial characteristics and gain mesenchymal properties. Such process is associated with cancer progression, with E-cadherin loss as the initial step of epithelial cell trans differentiation to the mesenchymal phenotype [4-7] (Figure 1).

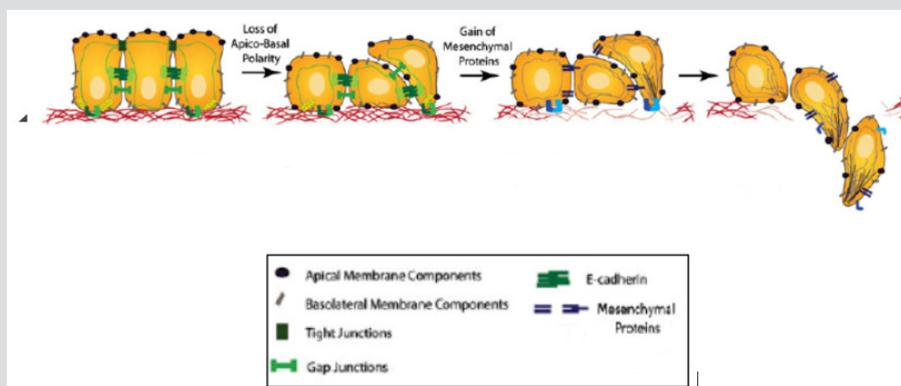

Figure 1: Epithelial-mesenchymal transition. Epithelial cells lose apico-basal polarity and the tight junctions are dissolved during epithelial-mesenchymal transition. Epithelial proteins, such as E-cadherin, are suppressed and mesenchymal proteins, such as vimentin and fibronectin, are super-expressed. These cells become fusiform and able to move and invade the extracellular matrix (Adapted from Micalizzi et al. 2010 (8)).

Pituitary adenomas are common tumors, with estimated prevalence of 16.7%. Autopsy studies have reported their presence in 20% to 25% of cases; therefore, they account for 10% to 15% of primary intracranial tumors [9]. These tumors are benign; however, they can become aggressive and invade other tissues. Factors leading to these tumors' growth and invasiveness are not completely understood [10], but some studies have shown that losses in adhesion protein expression can be associated with pituitary adenoma pathogenesis and contribute to tumor aggressiveness.

Findings

The herein assessed studies described the ECAD immunohistochemical positivity on most pituitary adenomas (Table 1). Kawamoto et al. [11] observed protein expression in all adenomas; Yamada et al. [12], found it in 39 out of 40 assessed cases; and Zhou et al. [13], in 93% of their sample. Other studies showed

positivity in 52% to 73% of adenomas [14 -16]. The research conducted by Elston et al. [15] also showed ECAD expression in cell nucleus through an antibody applied to the ECAD's cytoplasmic domain. It suggests that extracellular domain disruption and nucleus translocation are events that may contribute to pituitary adenoma pathogenesis. The research conducted by Fougner and his group included 80 acromegalic patients, of whom 41 (51.2%) had strong ECAD expression, 18 (22.5%) had intermediary expression and 21 (26.3%) had no expression on the cytoplasmic membrane. Elston et al. [15] assessed 10 GH producing adenomas, of whom 4 had strong to moderate immunohistochemical expression for ECAD, 2 had weak expression for it and 4 had none. They also identified positivity in 96.7% of the acromegalic patients [17]. Other authors reported lower ECAD expression on the cytoplasmic membrane of GH producing adenomas with prominent fibrous bodies than on other pituitary adenoma subtypes.

Table 1: Assessed studies about E-cadherin expression in pituitary adenomas based on the following variables: Author/year, sample, percentage of E-cadherin expression according to the used technique and its relation to tumor invasiveness.

Author/year	Sample	% Percentage of E-Cadherin expression(technique)	Relation between E-Cadherin and tumor Invasiveness
Kawamoto et al. [11]	30 pituitary adenomas	100% (IH)	Negative relation
Yamada et al. [12]	40 nonfunctioning adenomas	97.5% (IH)	Negative relation
Qian et al. [14]	69 functioning and nonfunctioning adenomas	38% regular expression 32% reduced expression 30% negative expression (IH)	Positive relation
Elston et al.[15]	10 GH producers	40% Strong to moderate expression 20% weak expression 40% negative expression (IH)	Negative relation. Relation between ECAD expression in the nucleus and invasiveness
	30 functioning and nonfunctioning adenomas	96.5% expression (PCR)	Data unavailable
Fougner et al. [16]	80 acromegalics	51.2% Strong expression 22.5% intermediary expression 26.3% negative expression (IH)	Positive relation
Zhou et al. [21]	41 nonfunctioning adenomas	Data unavailable (IH e PCR)	Positive relation
Zhou et al. [13]	91 functioning adenomas	93.4% (IH)	Positive relation
Chauvet et al. [22]	52 functioning adenomas	Data unavailable (IH e PCR)	Positive relation
Mendes et al. [17]	35 acromegalics	96.7% (IH)	Negative relation
		50% (PCR)	

This outcome suggests that ECAD may be involved in the emergence of fibrous bodies [14,18-20]. There are few studies about ECAD gene expression in pituitary adenomas. The research conducted by Elston et al. [15] showed ECAD expression in 29 out

of 30 assessed pituitary adenomas, whereas Mendes et al. [17] found it in 50% of their sample. According to research that have assessed the methylation of CDH1, up to 37% of pituitary adenomas have hypermethylation. The role of ECAD in pituitary adenoma

invasiveness is not yet fully known, it remains inconclusive see Table 1. Four studies about the functioning and nonfunctioning pituitary adenomas did not find correlation between ECAD gene or immunohistochemical expression and tumor invasiveness [11-17]. In the study conducted by Elston et al. [15], only ECAD nuclear expression was related to tumor invasiveness. On the other hand, Zhou et al. [21] reported that ECAD expression was significantly lower in invasive tumors in a research whose E-cadherin expression was assessed through immunohistochemistry and RT-PCR applied to nonfunctioning pituitary adenomas. Qian et al. [14] observed significant reduction in ECAD immunohistochemical expression in invasive tumors and macroadenomas.

The research conducted by Zhou et al. [13] with 91 pituitary adenomas showed significantly reduced ECAD immunohistochemical expression in invasive and recurrent tumors. Fougner et al. [16], in a study with acromegalic patients, reported negative relation among ECAD immunohistochemical expression, tumor invasiveness, tumor size and somatostatin analog response. The research conducted by Chauvet et al. [22] with GH producing adenomas reported significantly reduced ECAD gene and immunohistochemical expression in invasive tumors. Interestingly, the agreement between PCR and immunohistochemistry methods is poor because, although they are complementary techniques, each one analyzes different aspects of the cell. RT-PCR aims at verifying whether the gene that produces protein is activated through mRNA analysis, whereas immunohistochemistry verifies the presence of proteins. Presence of mutation in a small proportion of tumor cells, disorders in post-transcriptional and post-translational physiological regulations or contamination of tumor mRNA with normal tissue can affect the final results. In addition, one can take into consideration the heterogeneity of the tumor and the fact that the immunohistochemically analyzed tissue was not exactly the same tissue fragment assessed through RT-PCR [23].

Conclusion

Several biological mechanisms are related to the emergence and development of pituitary adenomas. Few researches assessed the presence of ECAD in these tumors and its impact on tumor invasiveness. The protein was identified in most tumors. Different results were observed in the assessed studies; thus, this outcome indicates that the pathogenesis of these tumors is complex. Further research are required to determinate the impact of ECAD on tumor development.

References

- Luo W, Fedda F, Lynch P, Tan D (2018) CDH1 Gene and Hereditary Diffuse Gastric Cancer Syndrome: Molecular and Histological Alterations and Implications for Diagnosis and Treatment. *Front Pharmacol* 9: 1421-1429.
- Moreno Bueno G, Cubillo E, Sarrío D, Peinado H, Rodríguez Pinilla SM, et al. (2006) Genetic profiling of epithelial cells expressing E-cadherin repressors reveals a distinct role for Snail, Slug, and E47 factors in epithelial-mesenchymal transition. *Cancer Res* 66(19): 9543-9556.
- Shah PP, Kakar SS (2011) Pituitary tumor transforming gene induces epithelial to mesenchymal transition by regulation of Twist, Snail, Slug, and E-cadherin. *Cancer Lett* 311(1): 66-76.
- Yamashita S, Miyagi C, Fukada T, Kagara N, Che YS, et al. (2004) Zinc transporter LIV1 controls epithelial-mesenchymal transition in zebrafish gastrula organizer. *Nature* 429(6989): 298-302.
- Ahmed N, Thompson EW, Quinn MA (2007) Epithelial-mesenchymal interconversions in normal ovarian surface epithelium and ovarian carcinomas: an exception to the norm. *J Cell Physiol* 213(3): 581-588.
- Schmalhofer O, Brabletz S, Brabletz T (2009) E-cadherin, beta-catenin, and ZEB1 in malignant progression of cancer. *Cancer Metastasis Rev* 28(1-2): 151-166.
- Vergara D, Merlot B, Lucot JP, Collinet P, Vinatier D, et al. (2010) Epithelial-mesenchymal transition in ovarian cancer. *Cancer Lett* 291(1): 59-66.
- Micalizzi DS, Farabaugh SM, Ford HL (2010) Epithelial-mesenchymal transition in cancer: parallels between normal development and tumor progression. *J Mammary Gland Biol Neoplasia* 15(2): 117-134.
- Ezzat S, Asa SL, Couldwell WT, Barr CE, Dodge WE, et al. (2004) The prevalence of pituitary adenomas: a systematic review. *Cancer* 101(3): 613-619.
- Jiang X, Zhang X (2013) The molecular pathogenesis of pituitary adenomas: an update. *Endocrinol Meta b (Seoul)* 28(4): 245-254.
- Kawamoto H, Mizoue T, Arita K, Tominaga A, Eguchi K, et al. (1997) Expression of epithelial cadherin and cavernous sinus invasion in human pituitary adenomas. *J Neurooncol* 34(2): 105-109.
- Yamada S, Ohyama K, Taguchi M, Takeshita A, Morita K, et al. (2007) A study of the correlation between morphological findings and biological activities in clinically nonfunctioning pituitary adenomas. *Neurosurgery* 61(3): 580-584.
- Zhou K, Jin H, Luo Y (2013) Expression and significance of E-cadherin and β -catenins in pituitary adenoma. *Int J SurgPathol* 21(4): 363-367.
- Qian ZR, Sano T, Yoshimoto K, Asa SL, Yamada S, et al. (2007) Tumor-specific downregulation and methylation of the CDH13 (H-cadherin) and CDH1 (E-cadherin) genes correlate with aggressiveness of human pituitary adenomas. *Mod Pathol* 20(12): 1269-1277.
- Elston MS, Gill AJ, Conaglen JV, Clarkson A, Cook RJ, et al. (2009) Nuclear Accumulation of E-Cadherin Correlates with Loss of Cytoplasmic Membrane Staining and Invasion in Pituitary Adenomas. *J ClinEndocrinolMetab* 94(4): 1436-1442.
- Fougner SL, Lekva T, Borota OC, Hald JK, Bollerslev J, et al. (2010) The expression of E-cadherin in somatotroph pituitary adenomas is related to tumor size, invasiveness, and somatostatin analog response. *J Clin Endocrinol Metab* 95(5): 2334-2342.
- Mendes GA, Haag T, Trott G, Rech CGSL, Ferreira NP, et al. (2017) Expression of E-cadherin, Slug and NCAM and its relationship to tumor invasiveness in patients with acromegaly. *Braz J MedBiol Res* 51(2): 1-8.
- Xu B, Sano T, Yoshimoto K, Yamada S (2002) Downregulation of E-cadherin and its undercoat proteins in pituitary growth hormone cell adenomas with prominent fibrous bodies. *Endocr Pathol Winter* 13(4): 341-351.
- Nishioka H, Haraoka J, Akada K (2003) Fibrous bodies are associated with lower GH production and decreased expression of E-cadherin in GH-producing pituitary adenomas. *ClinEndocrinol (Oxf)* 59(6): 768-772.
- Sano T, Rong QZ, Kagawa N, Yamada S (2004) Down-regulation of E-cadherin and catenins in human pituitary growth hormone-producing adenomas. *Front Horm Res* 32(3): 127-132.
- Zhou W, Song Y, Xu H, Zhou K, Zhang W, et al. (2011) In nonfunctional pituitary adenomas, estrogen receptors and slug contribute to development of invasiveness. *J Clin Endocrinol Metab* 96(8): 1237-1245.

22. Chauvet N, Romanò N, Meunier AC, Galibert E, Fontanaud P, et al. (2016) Combining cadherin expression with molecular markers discriminates invasiveness in growth hormone and prolactin pituitary adenomas. *J Neuroendocrinol* 28(2): 1-11.
23. Paja FM, Ugalde OA, Fuertes TE, Oleaga AA (2017) Immunohistochemical detection of the BRAF V600E mutation in papillary thyroid carcinoma. Evaluation against real-time polymerase chain reaction. *Endocrinol Diabetes Nutr* 64(2): 75-81.

ISSN: 2574-1241

DOI: 10.26717/BJSTR.2019.15.002731

Graziella Alebrant Mendes. Biomed J Sci & Tech Res



This work is licensed under Creative Commons Attribution 4.0 License

Submission Link: <https://biomedres.us/submit-manuscript.php>



Assets of Publishing with us

- Global archiving of articles
- Immediate, unrestricted online access
- Rigorous Peer Review Process
- Authors Retain Copyrights
- Unique DOI for all articles

<https://biomedres.us/>